# PALPAZIONE ANATOMICA FUNZIONALE

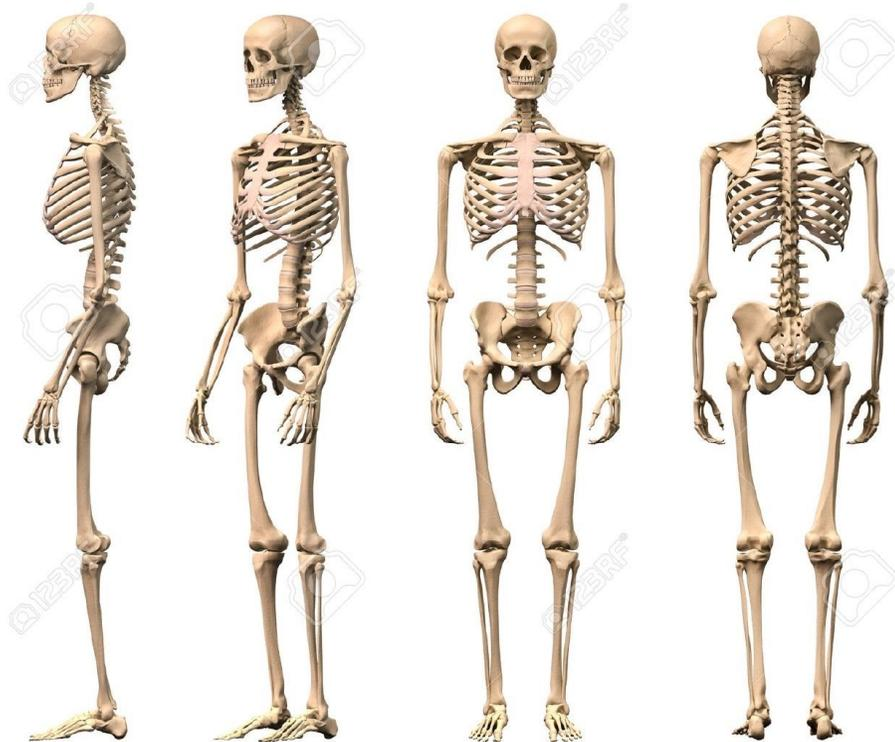

INTERNATIONAL  
OSTEOPATHIC  
ACADEMY



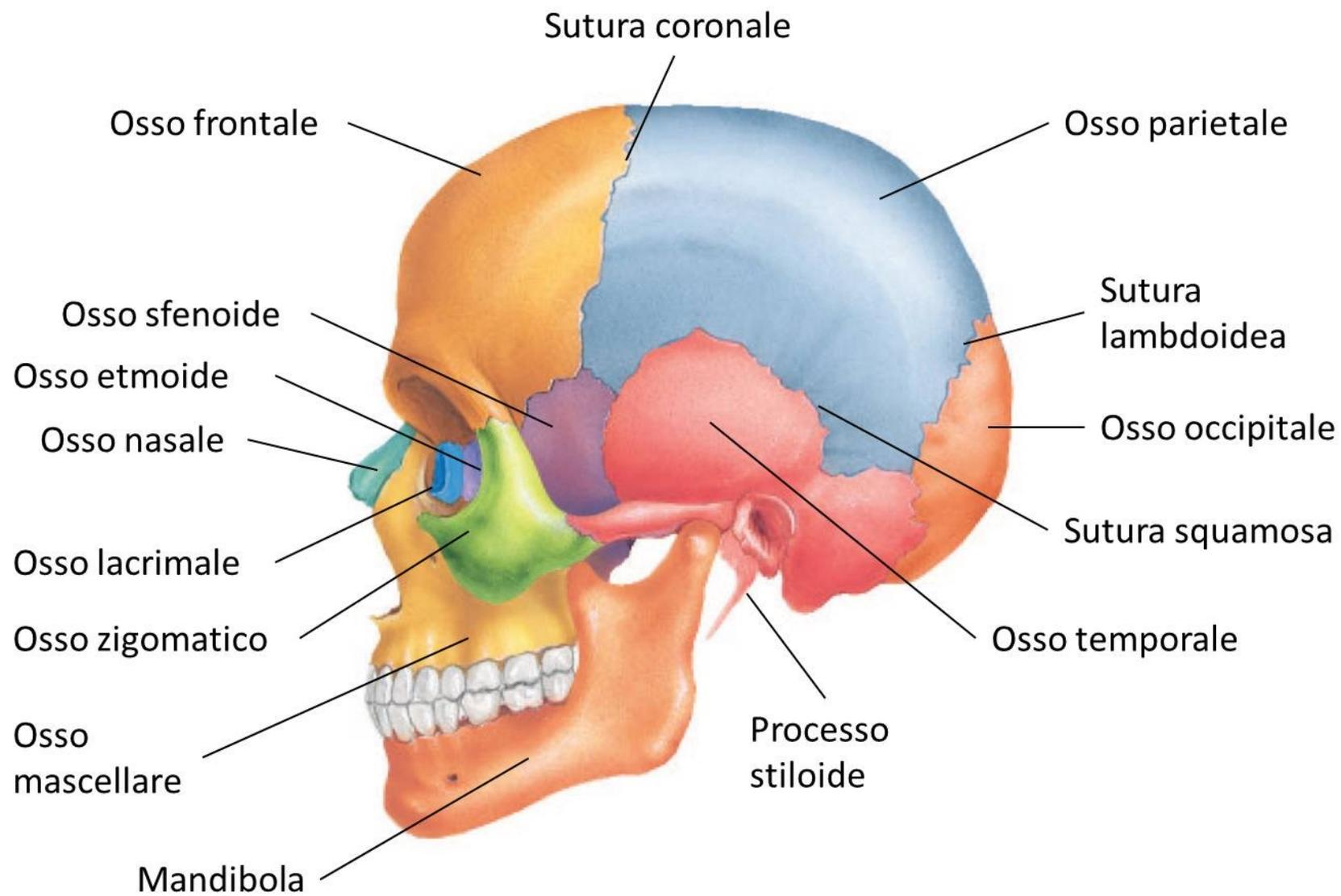

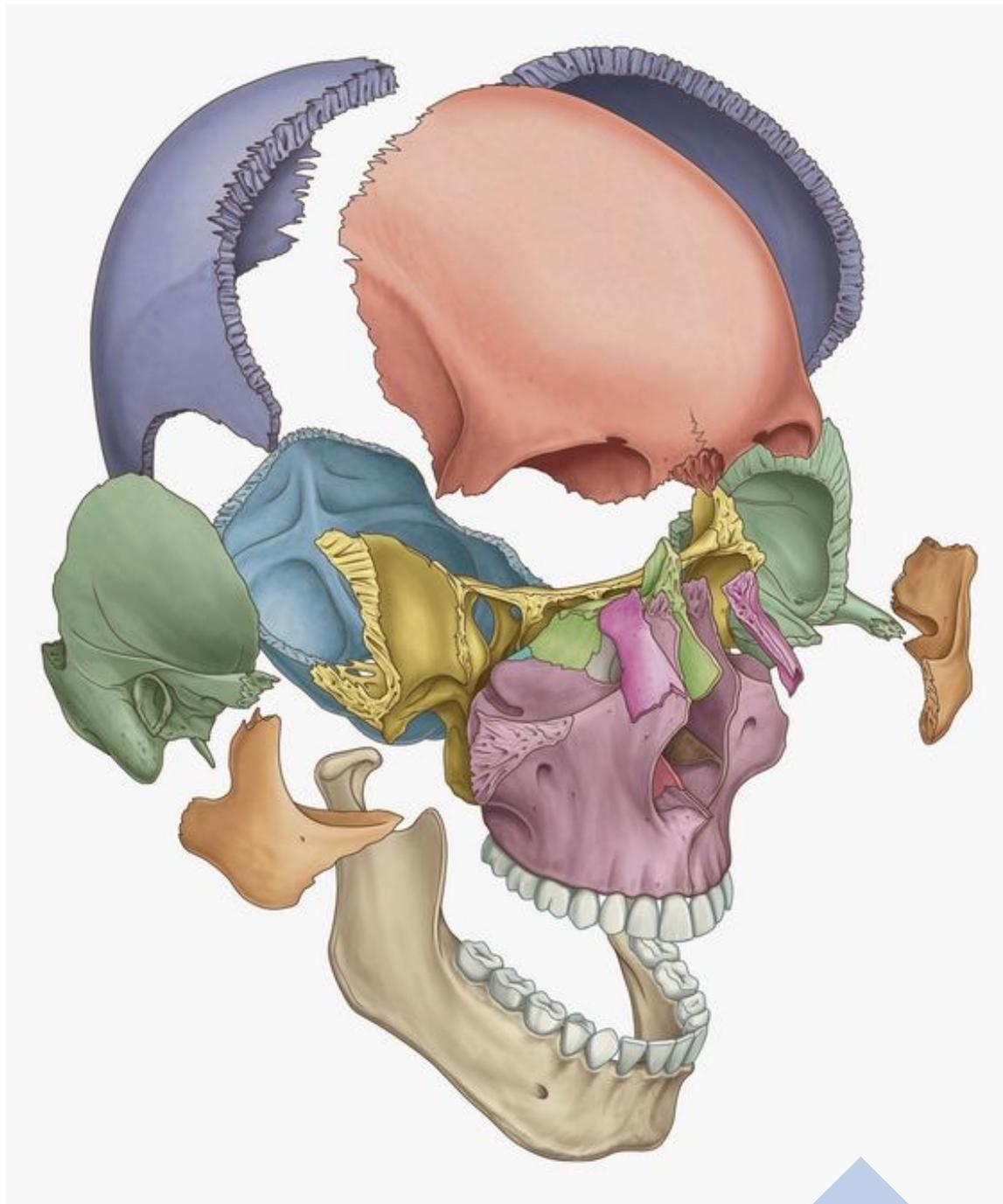

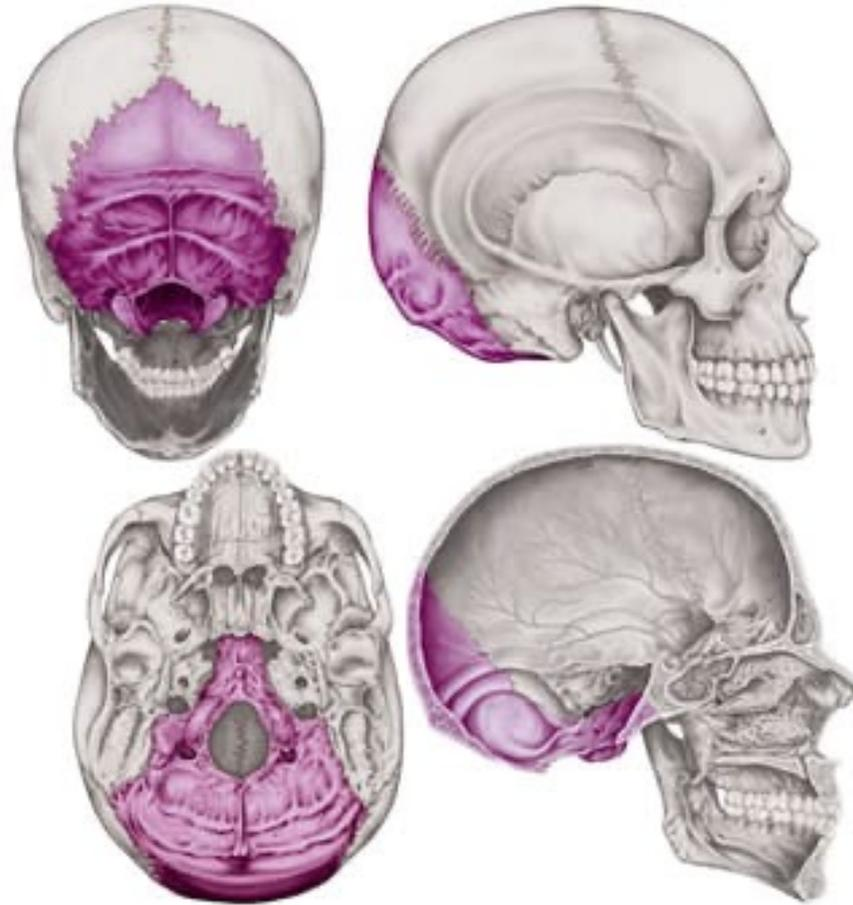

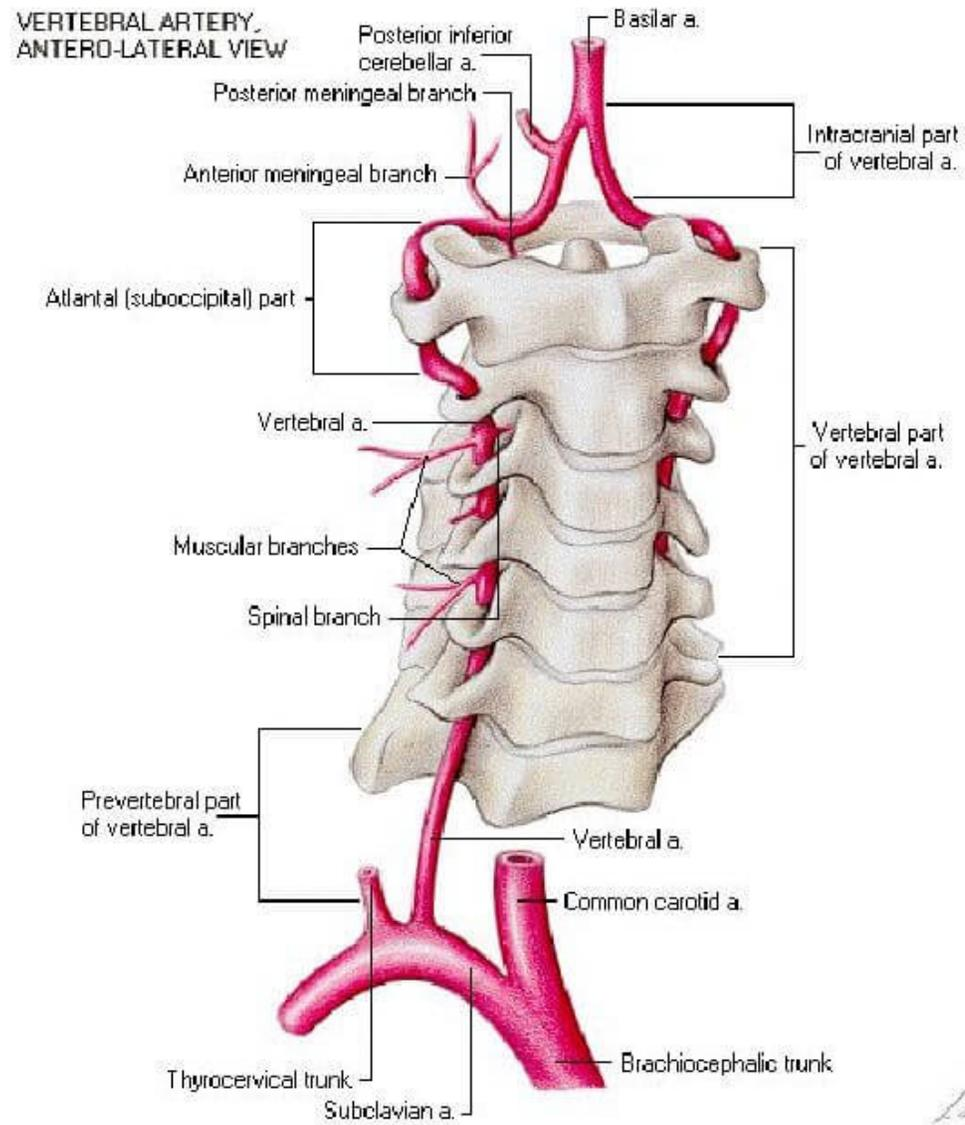

*Schlegel*

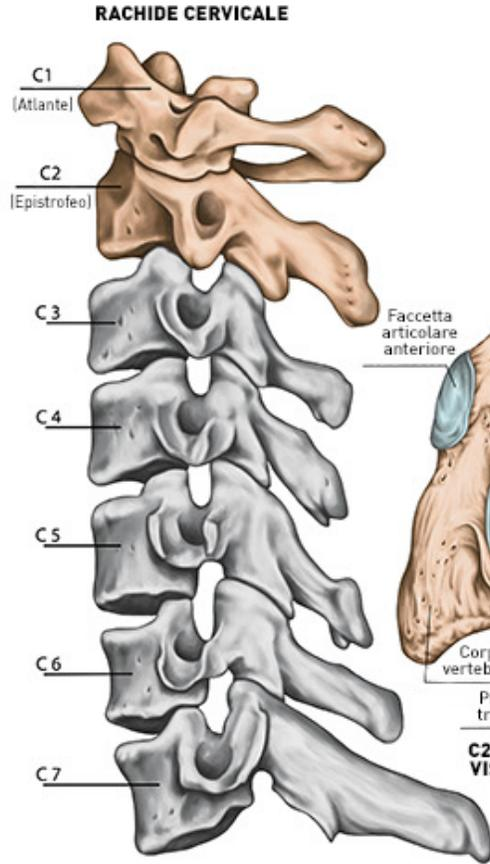

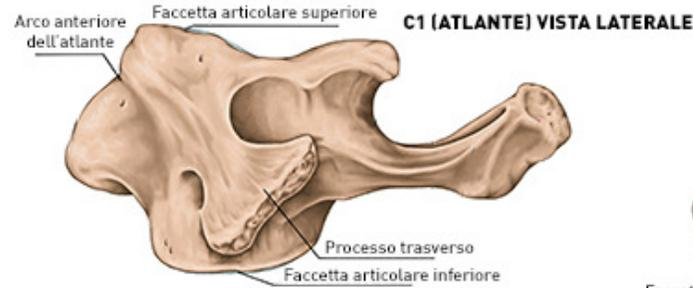

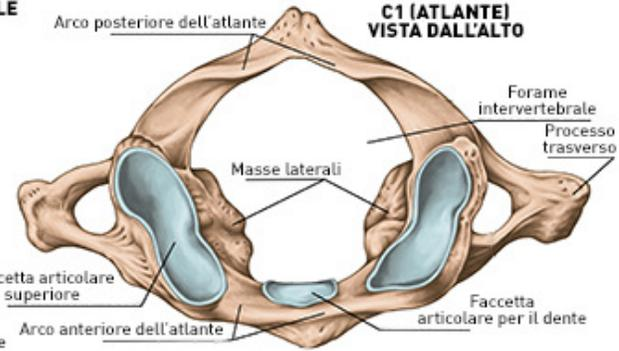

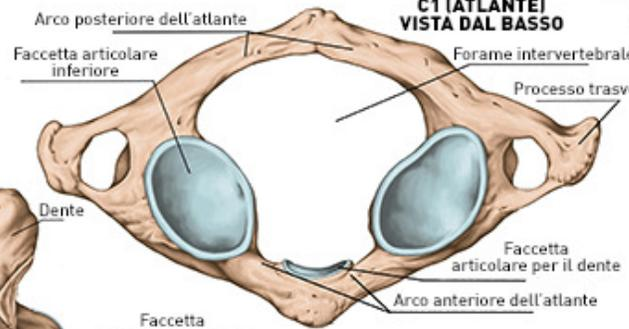

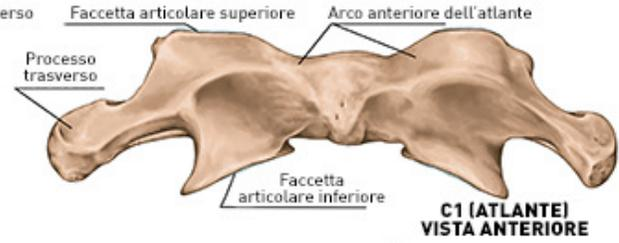

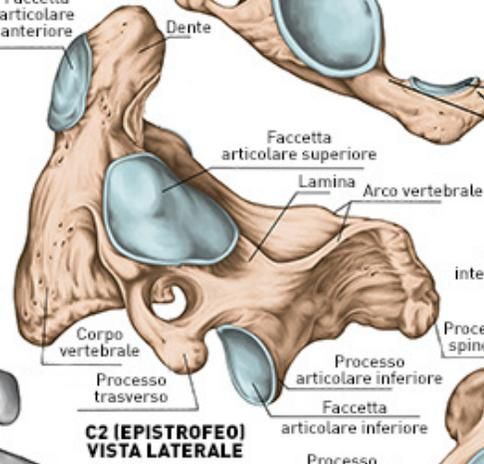

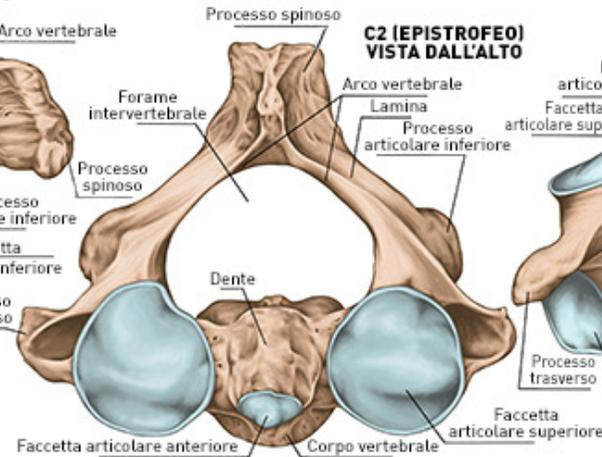

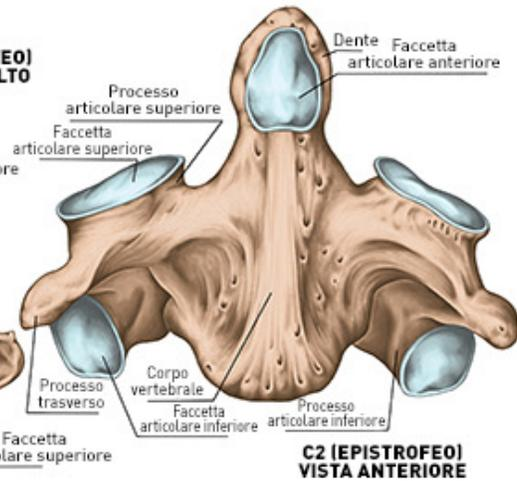

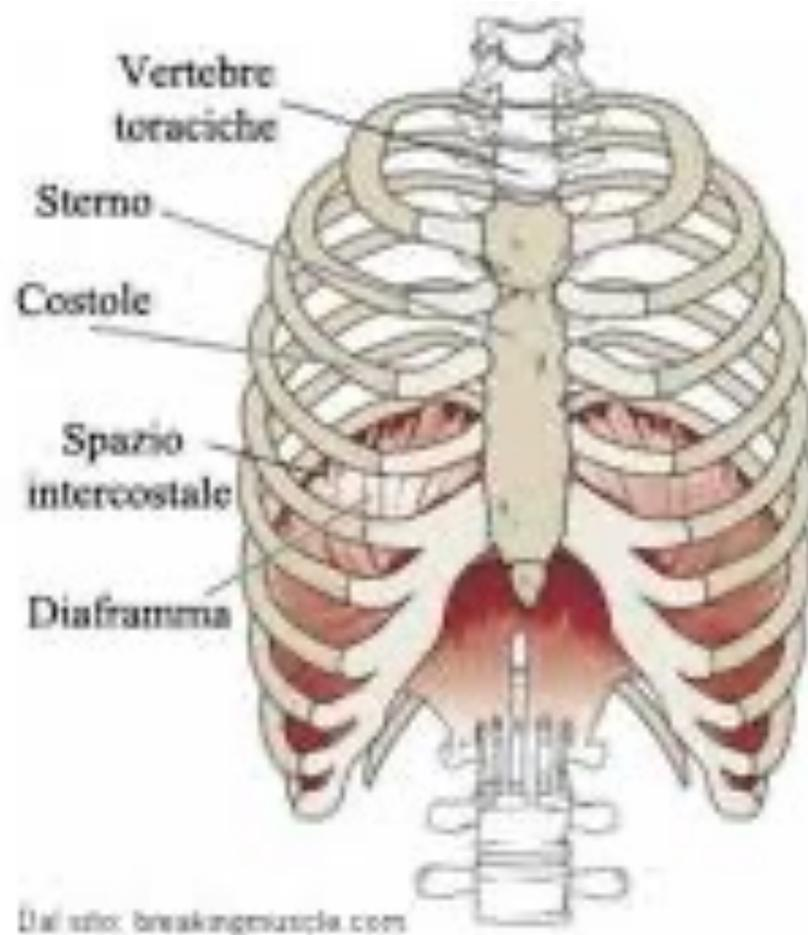

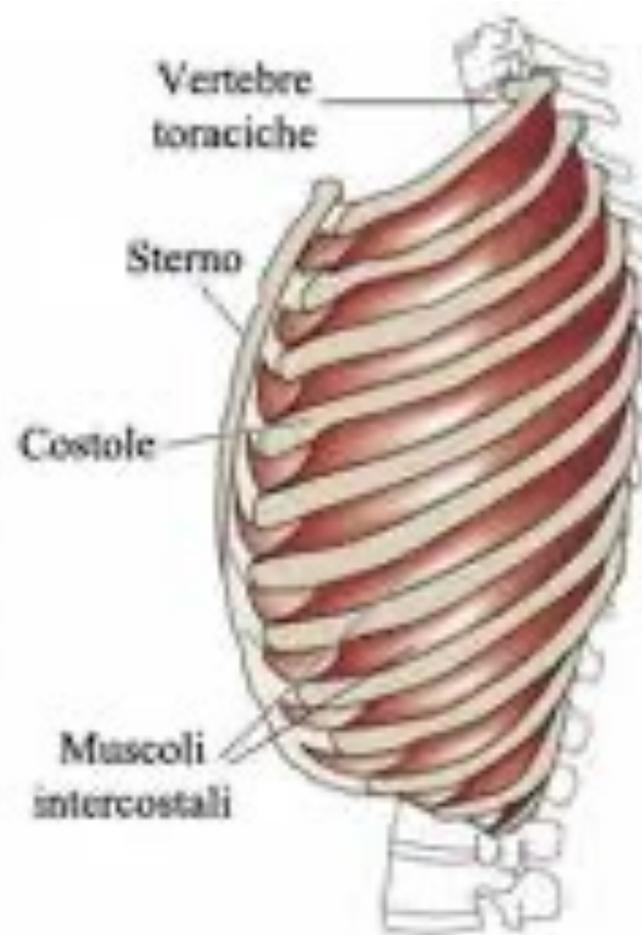

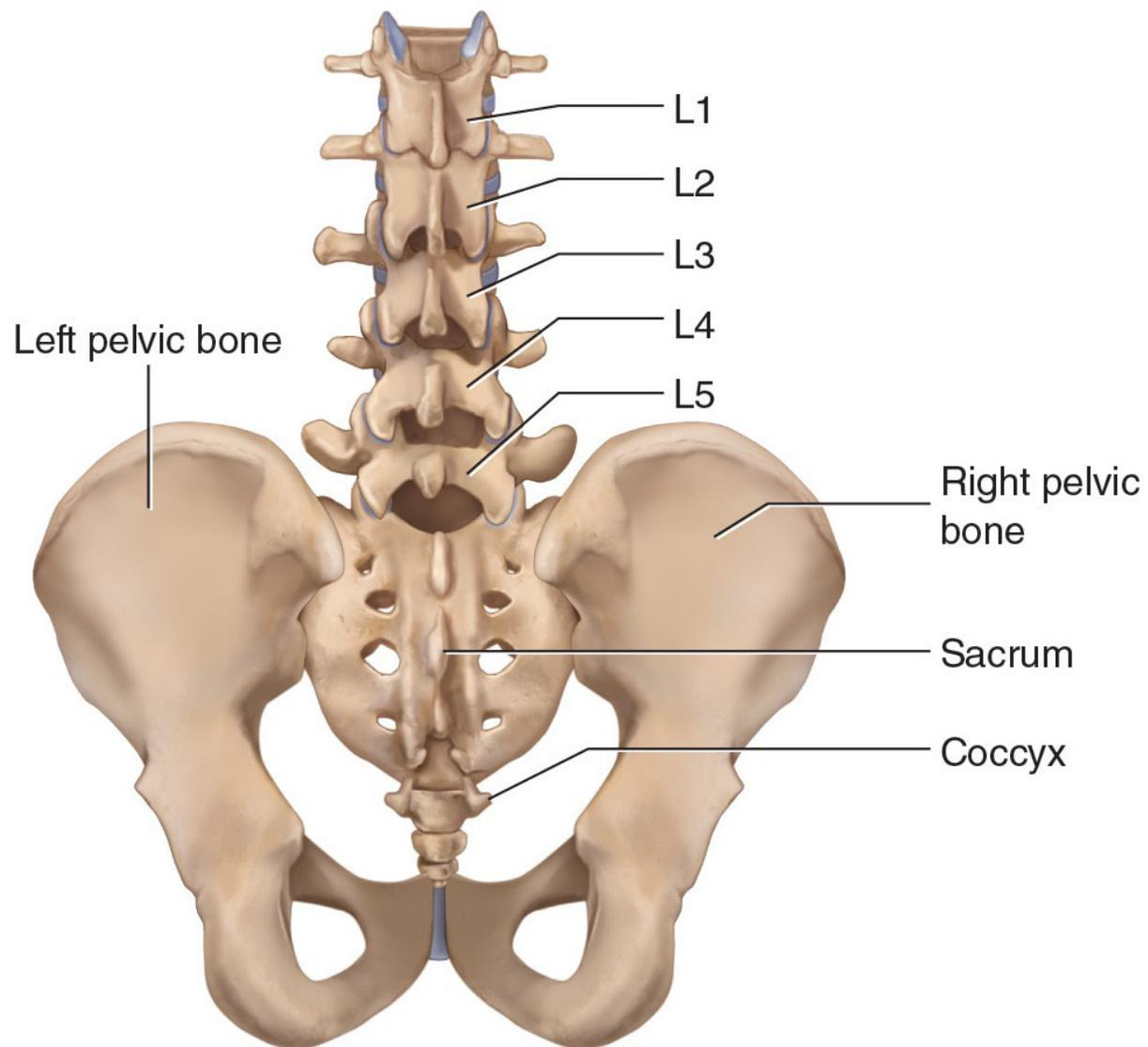

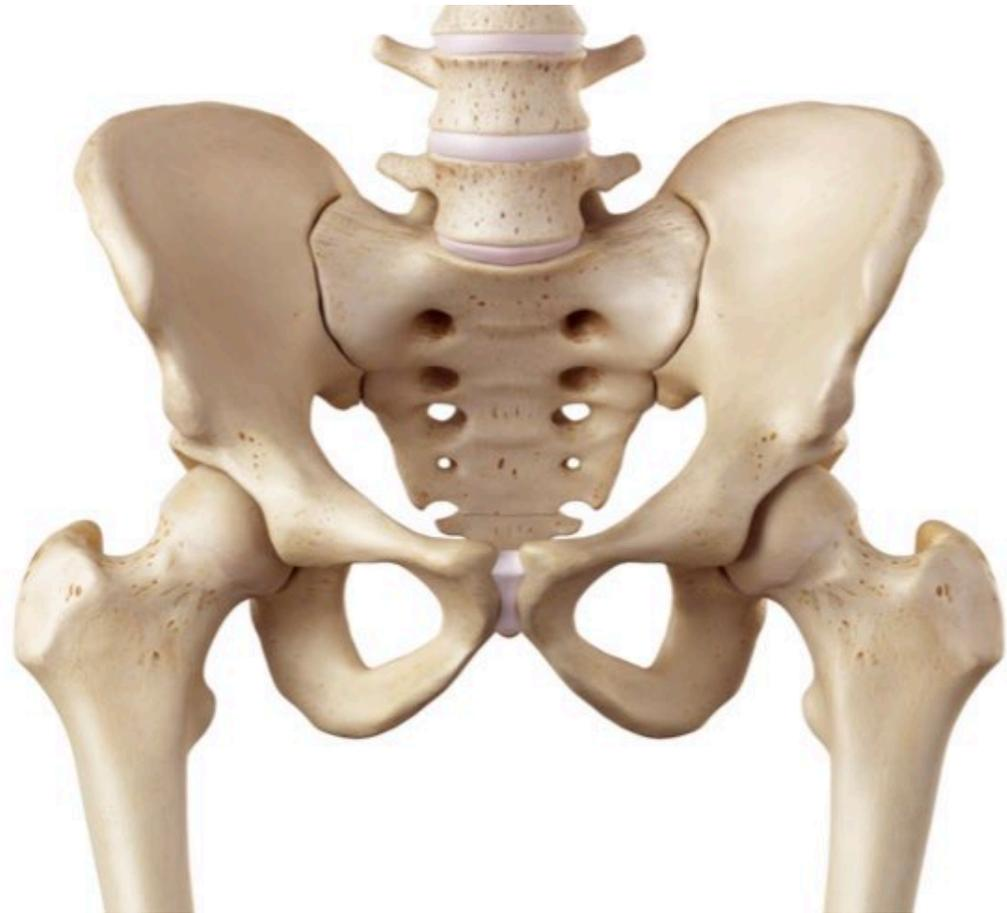

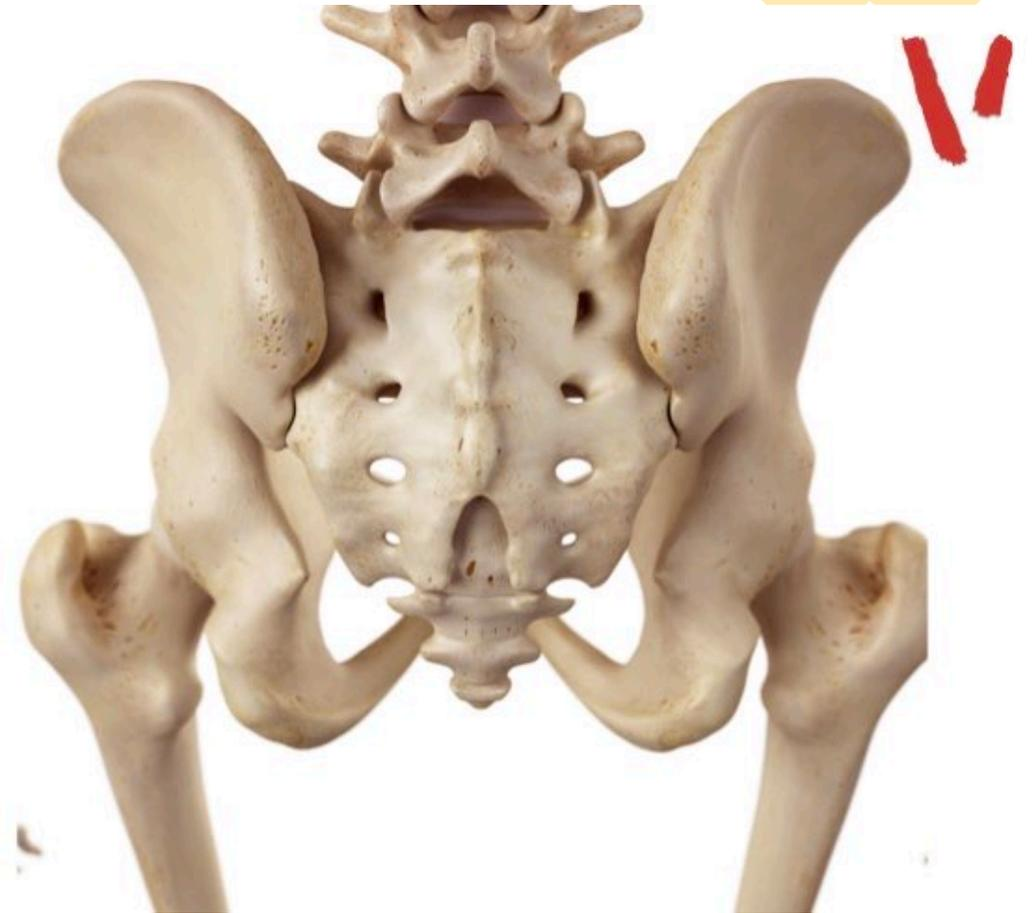

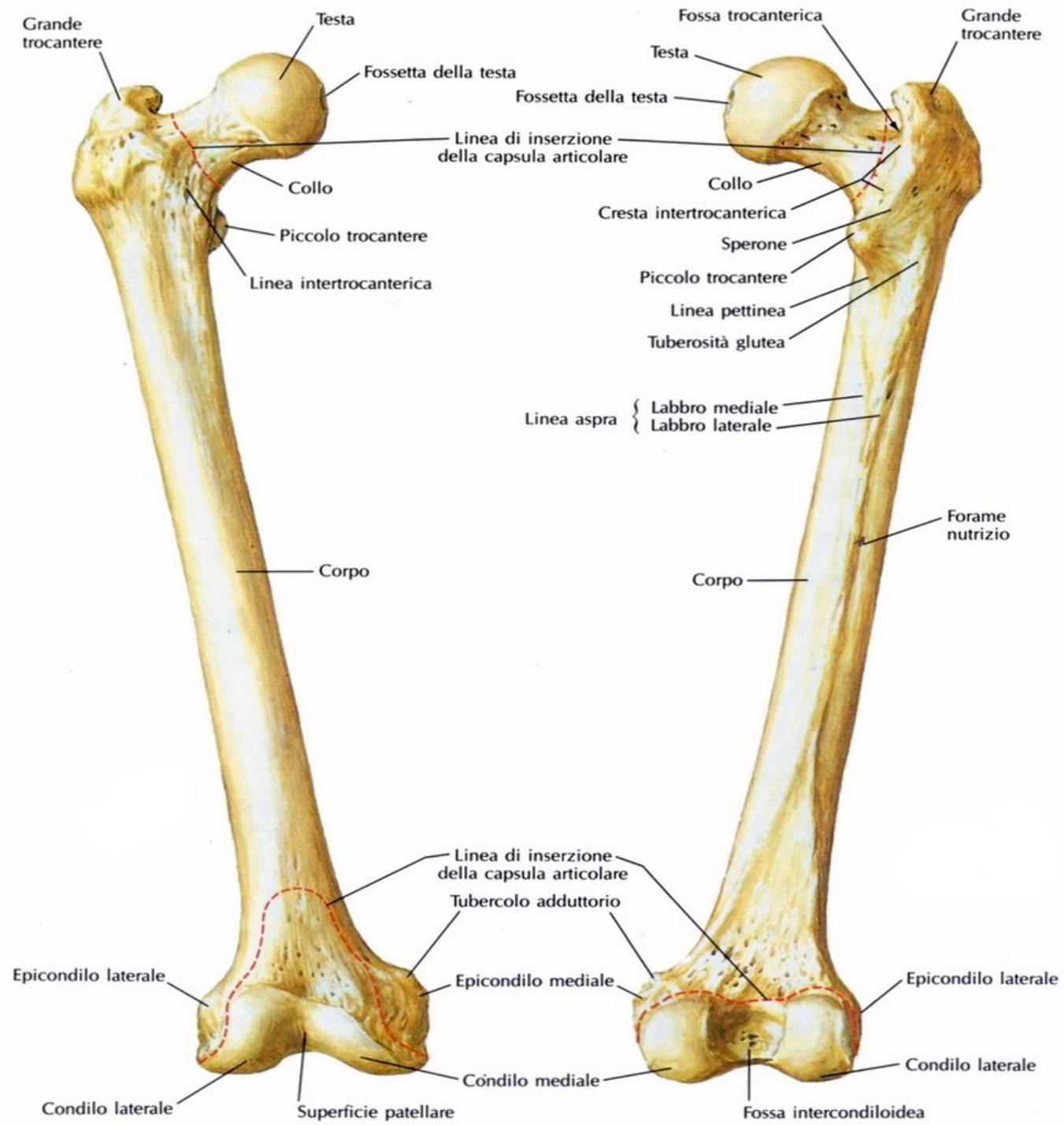

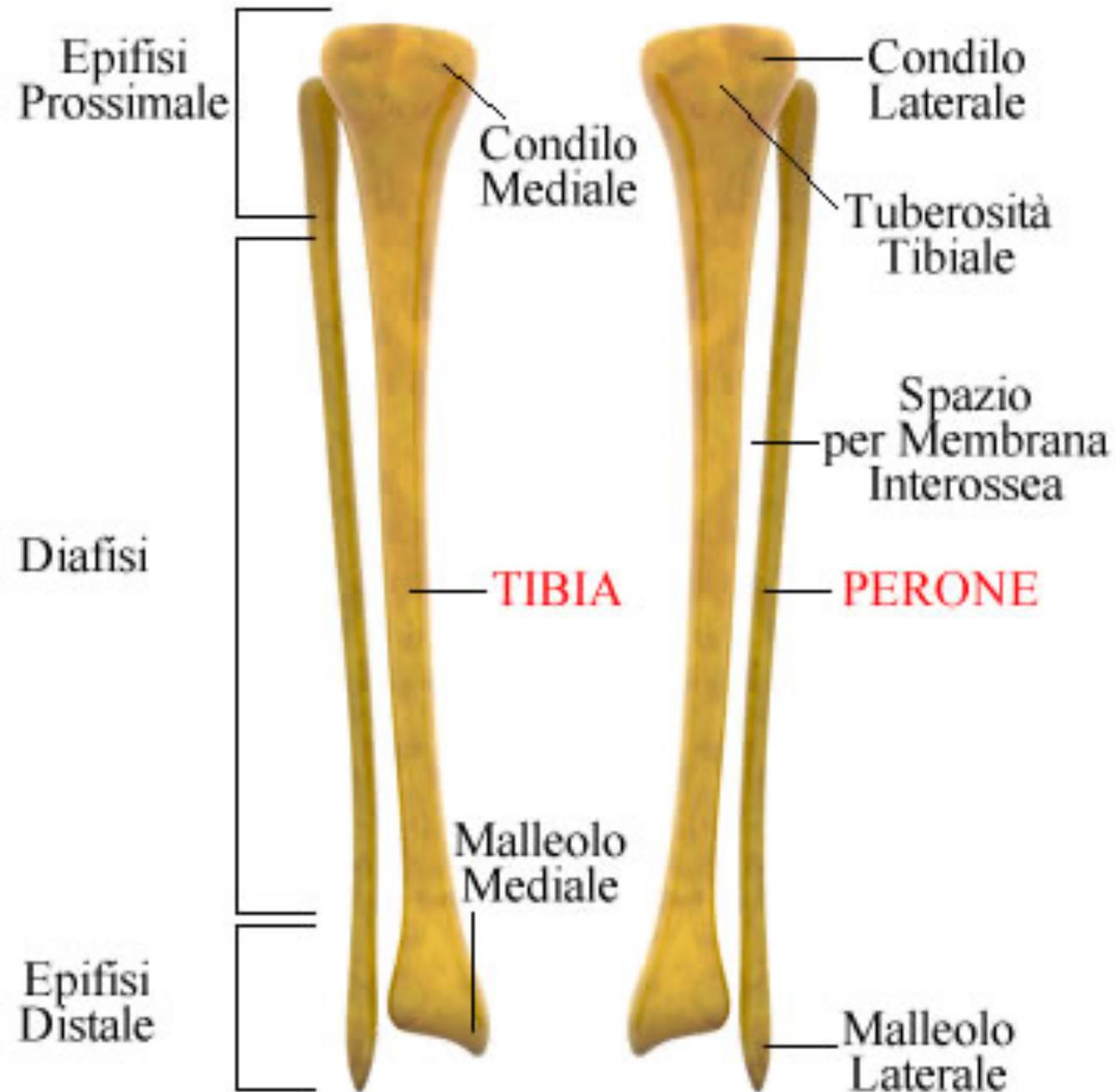

**inserzioni tendinee e legamenti della pianta del piede**



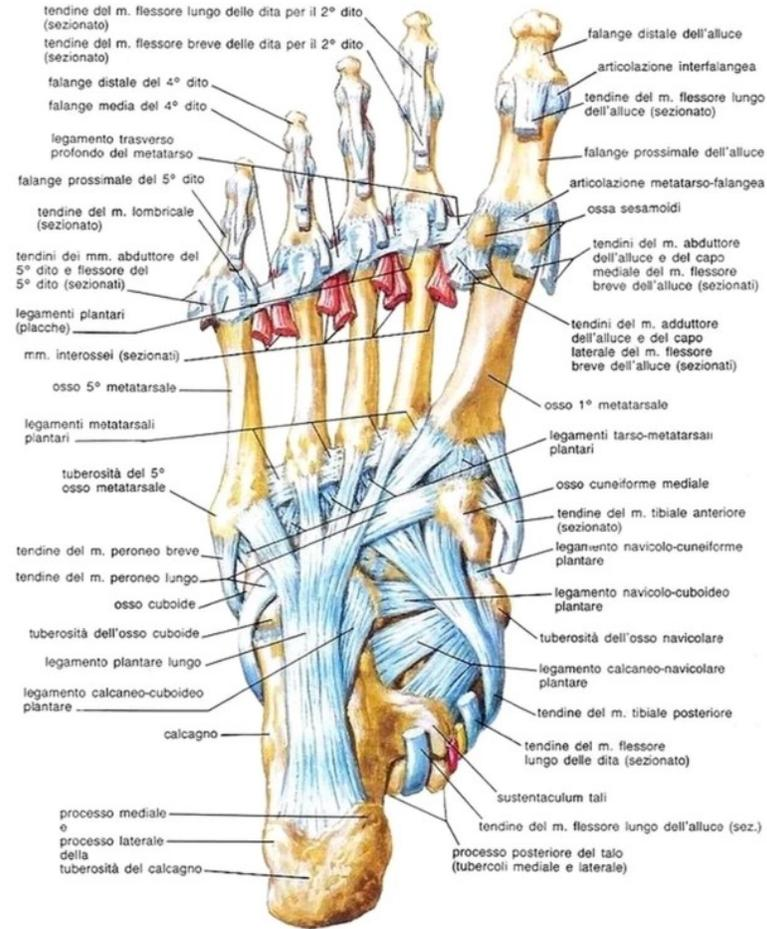

**capsule e legamenti delle articolazioni metatarso-falangee e interfalangee (veduta laterale)**





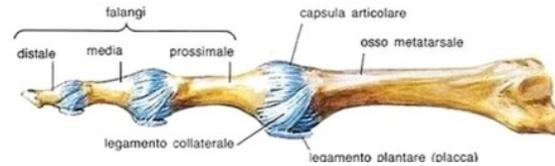

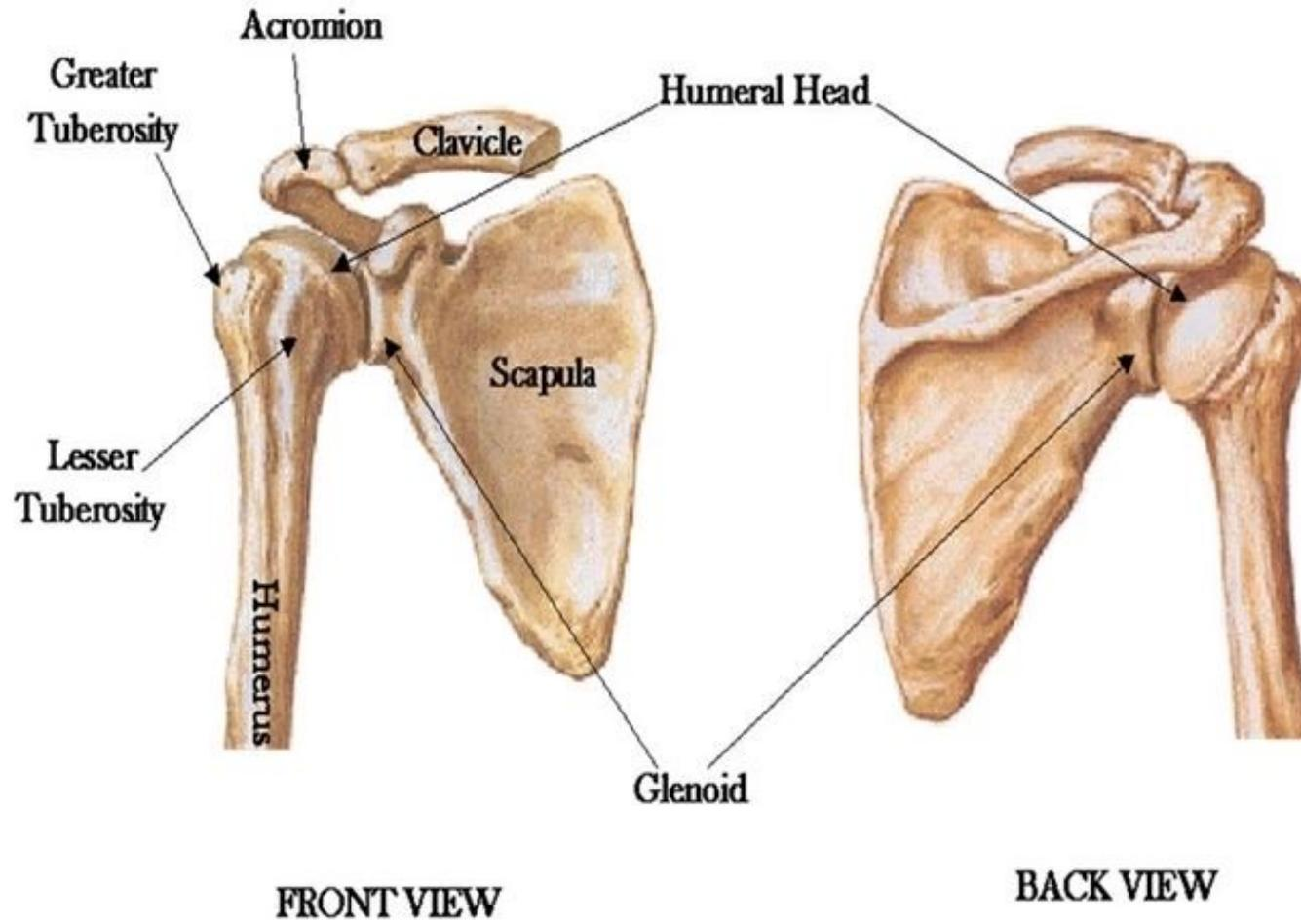

## Gomito di destra



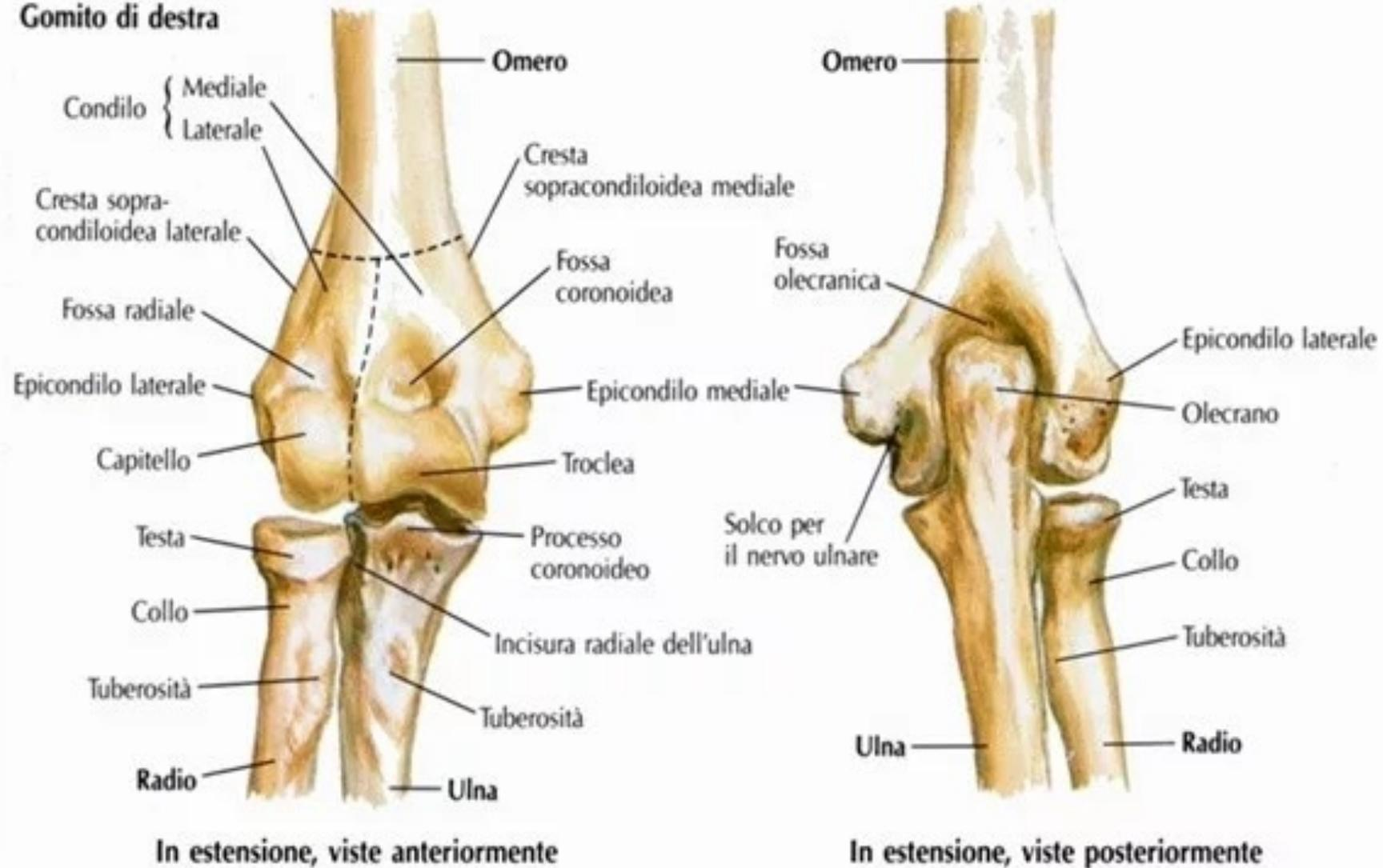

# OSSA DELLA MANO



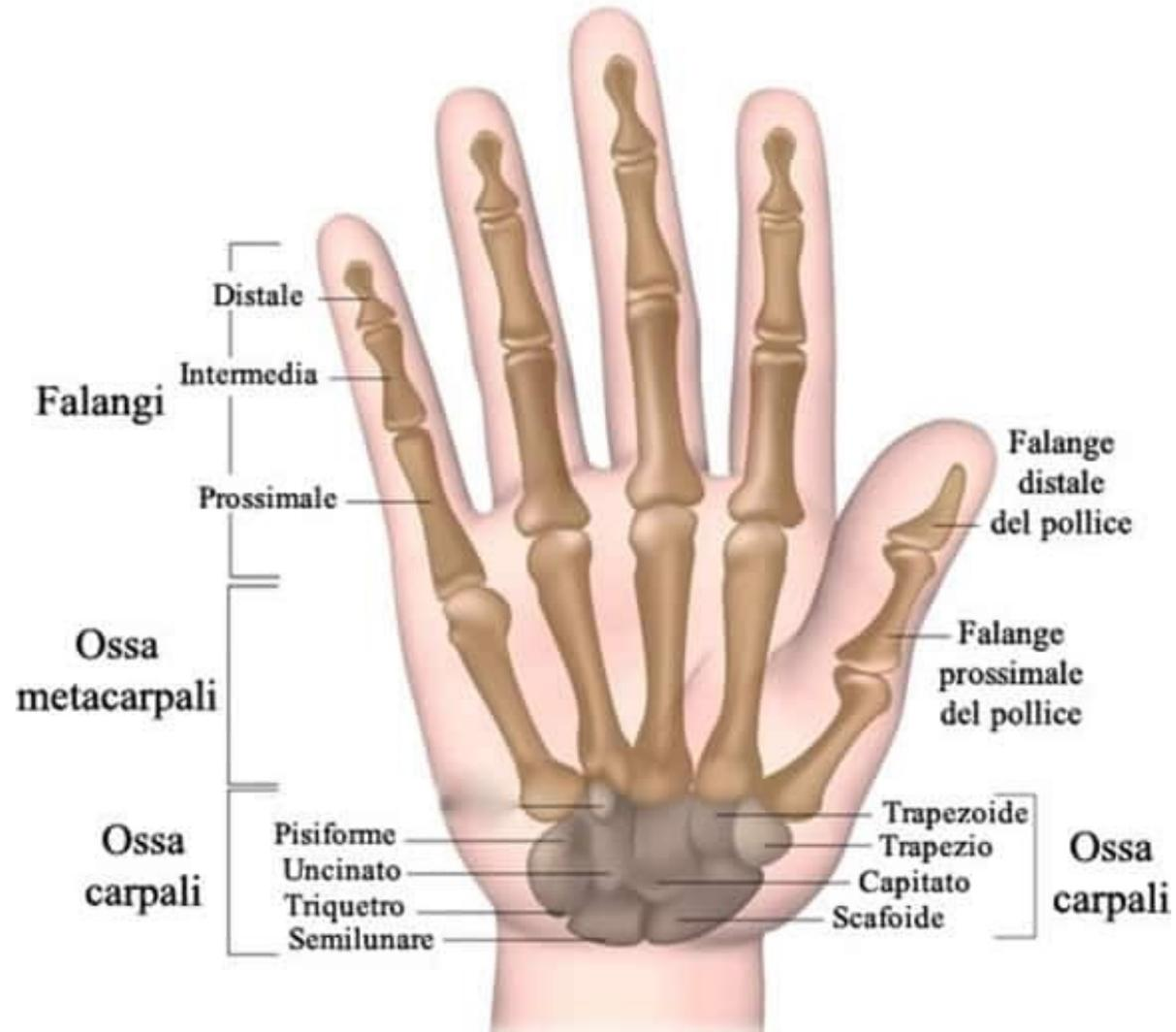

# CONCLUSIONE

GRAZIE PER L'ATTENZIONE



INTERNATIONAL  
OSTEOPATHIC  
ACADEMY